AMENA BEE 08/10/2020 17:13:06

74 Years Female SRINIVASA HEART CENTRE,HNK,WGL.

Rate	84	. SINUS RHYTHM	normal P axis, V-rate 50- 99
RR	714	. ATRIAL PREMATURE COMPLEX	SV complex w/ short R-R interval
PR	217	. PROBABLE LEFT ATRIAL ENLARGEMENT	P >50mS, <-0.10mV V1
QRSD	98	. ABNORMAL R-WAVE PROGRESSION, EARLY TRANSITION	QRS area>0 in V2
QT	475	. LVH WITH SECONDARY REPOLARIZATION ABNORMALITY	multi-LVH criteria, abnrm ST-T
QTcB	562	. PROLONGED QT INTERVAL	QTc >500mS
QTcF	531	. BASELINE WANDER IN LEAD(S) I	

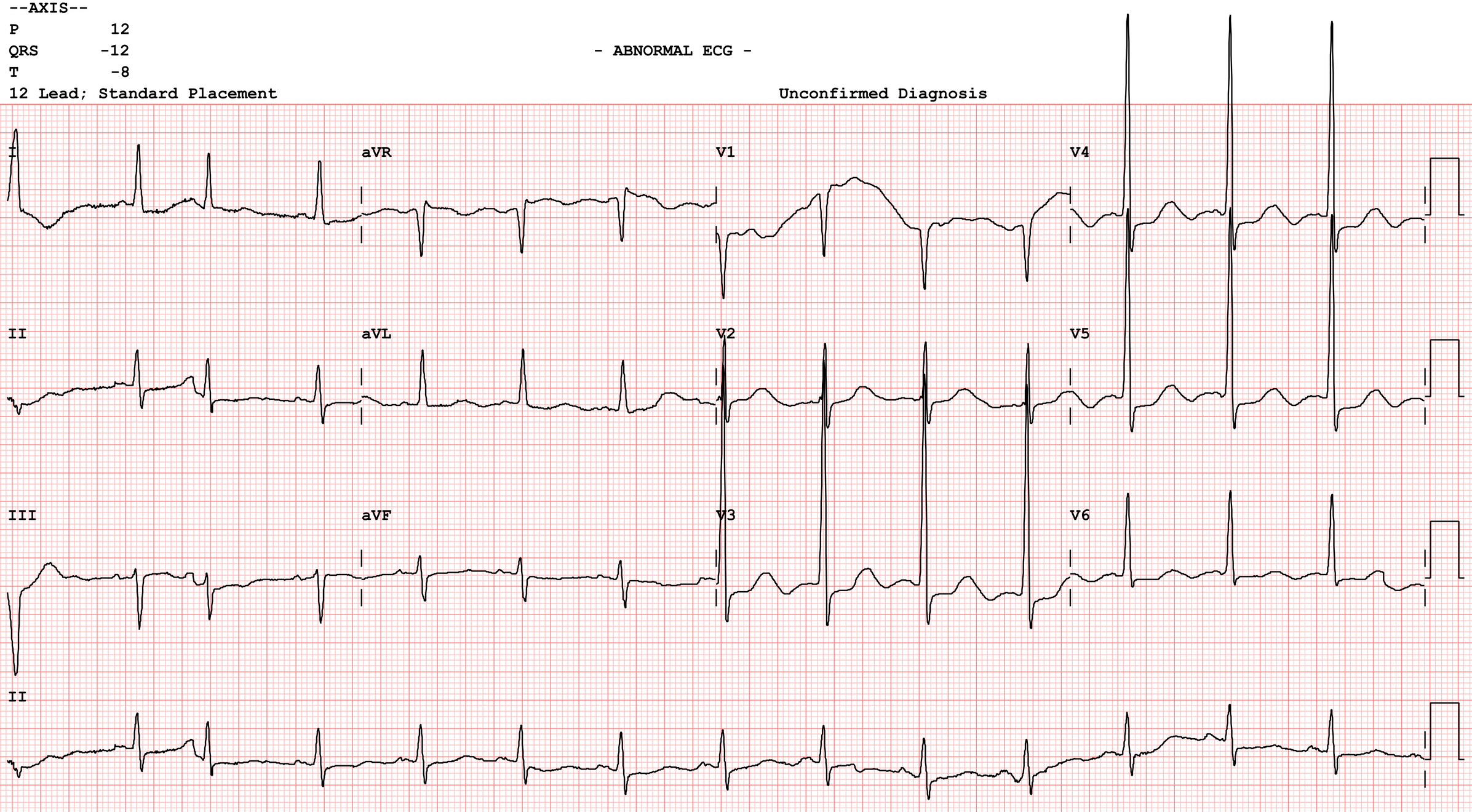
--AXIS--

P	12
QRS	-12
T	-8

- ABNORMAL ECG -

12 Lead; Standard Placement

Unconfirmed Diagnosis



Device: Speed: 25 mm/sec Limb: 10 mm/mV Chest: 10.0 mm/mV F 60~ 0.15-150 Hz 100B CL P?